1/34

FIG. 1



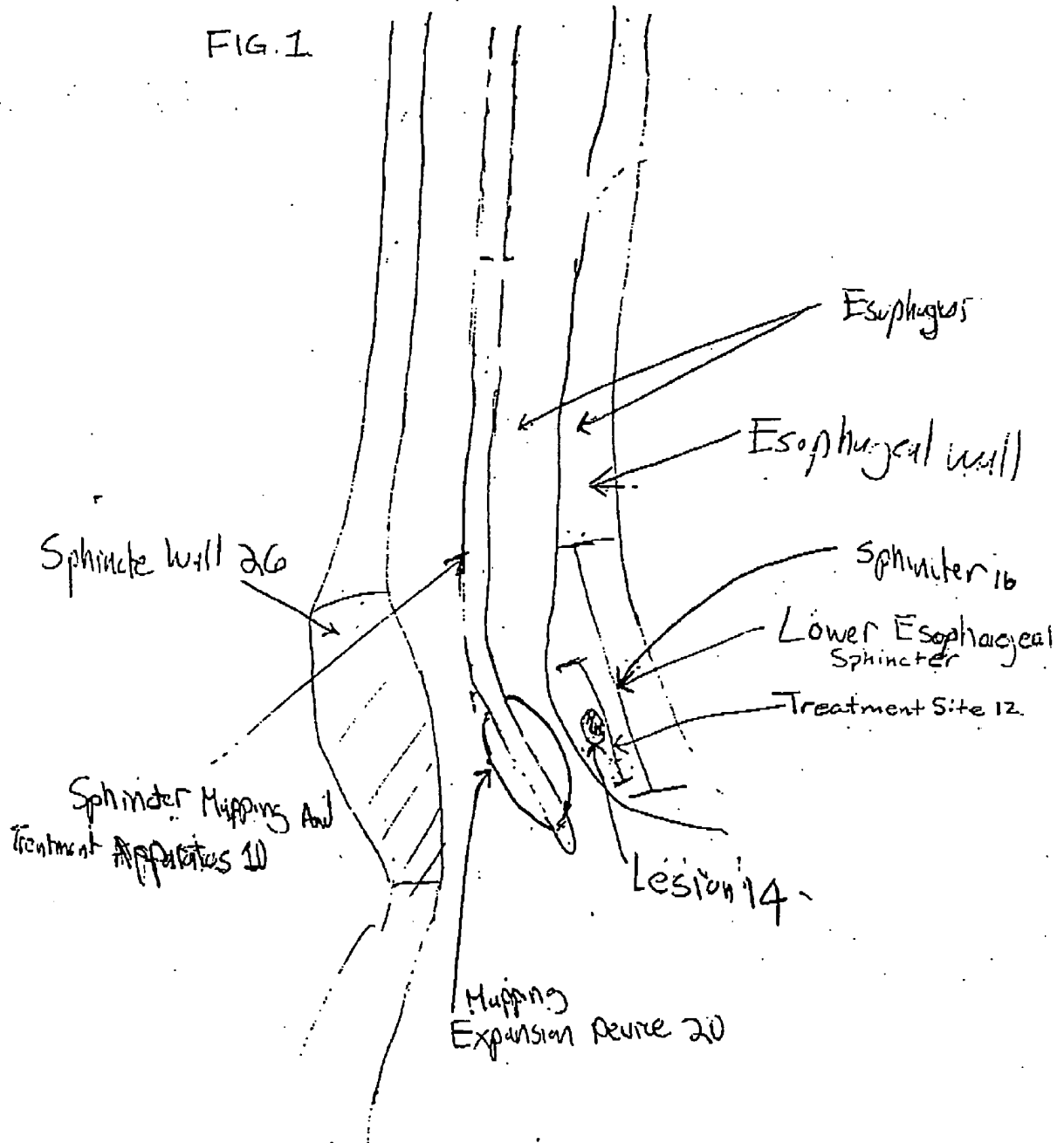

2/34

FIG. 2



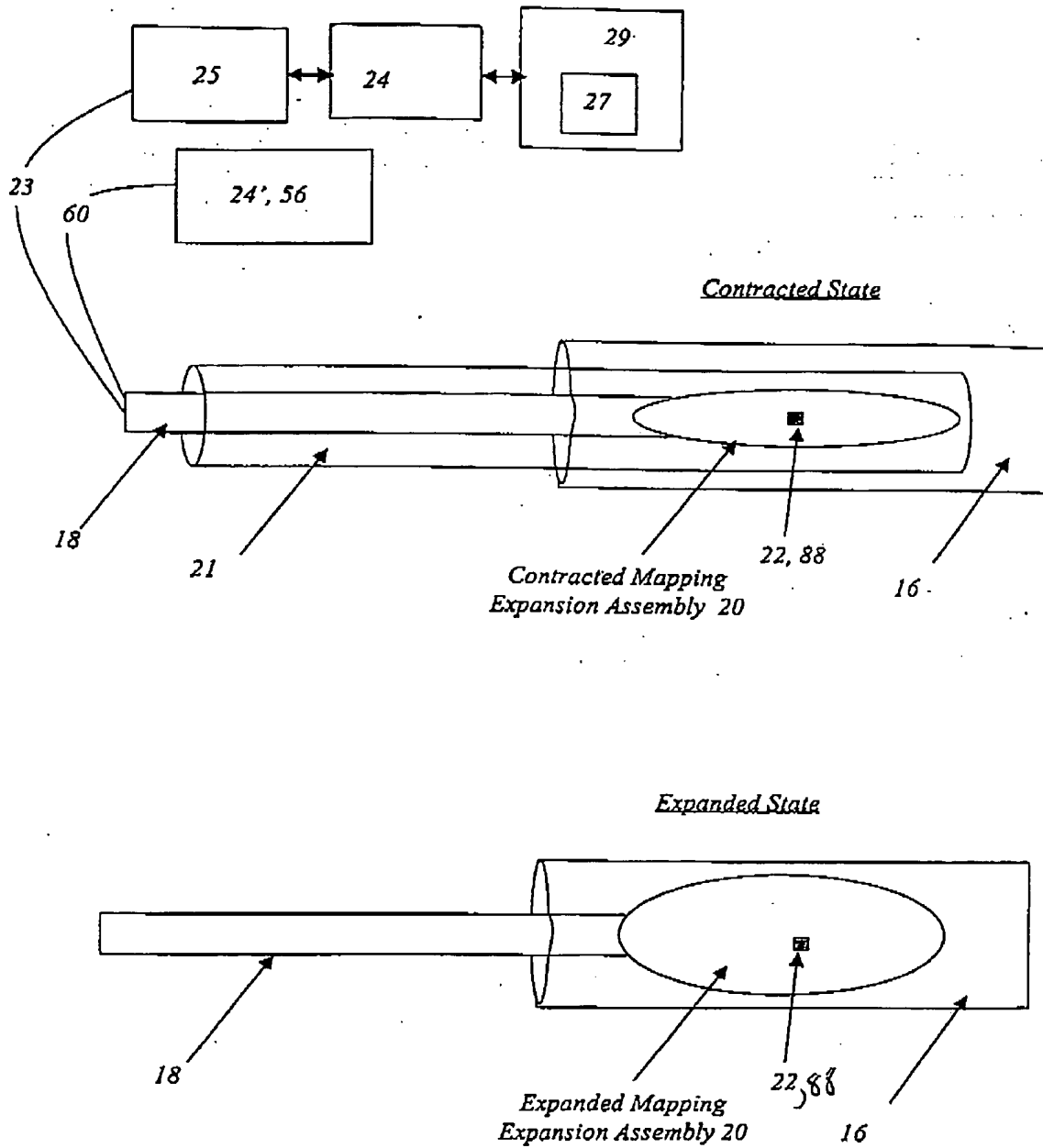

3/34

FIG. 3



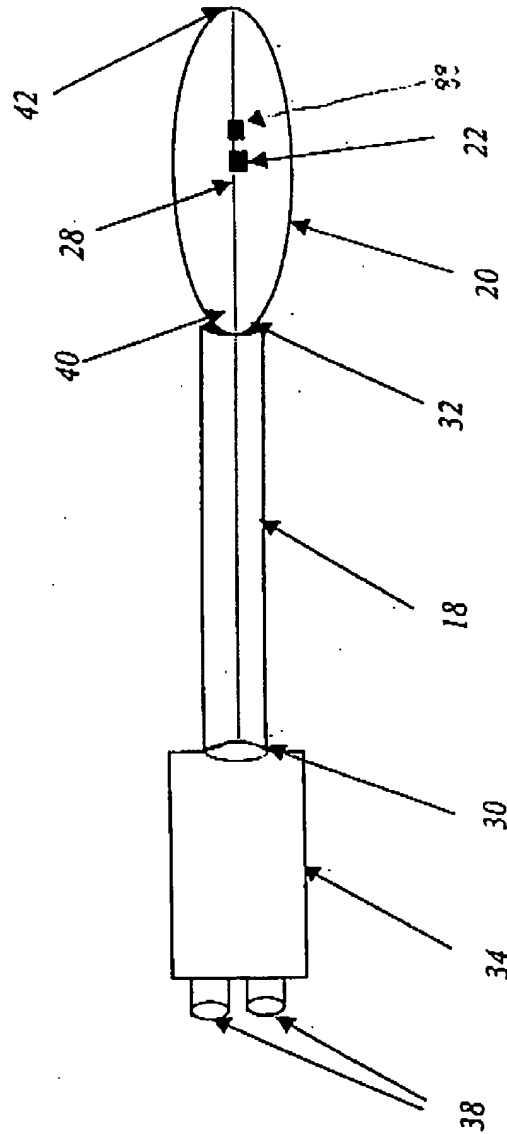

4/34

FIG. 4A



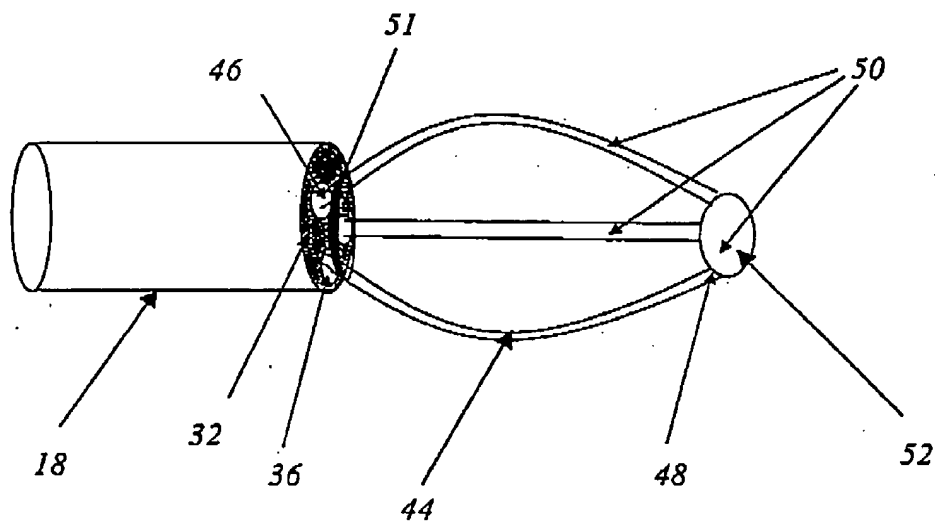

5/34

FIG. 4B



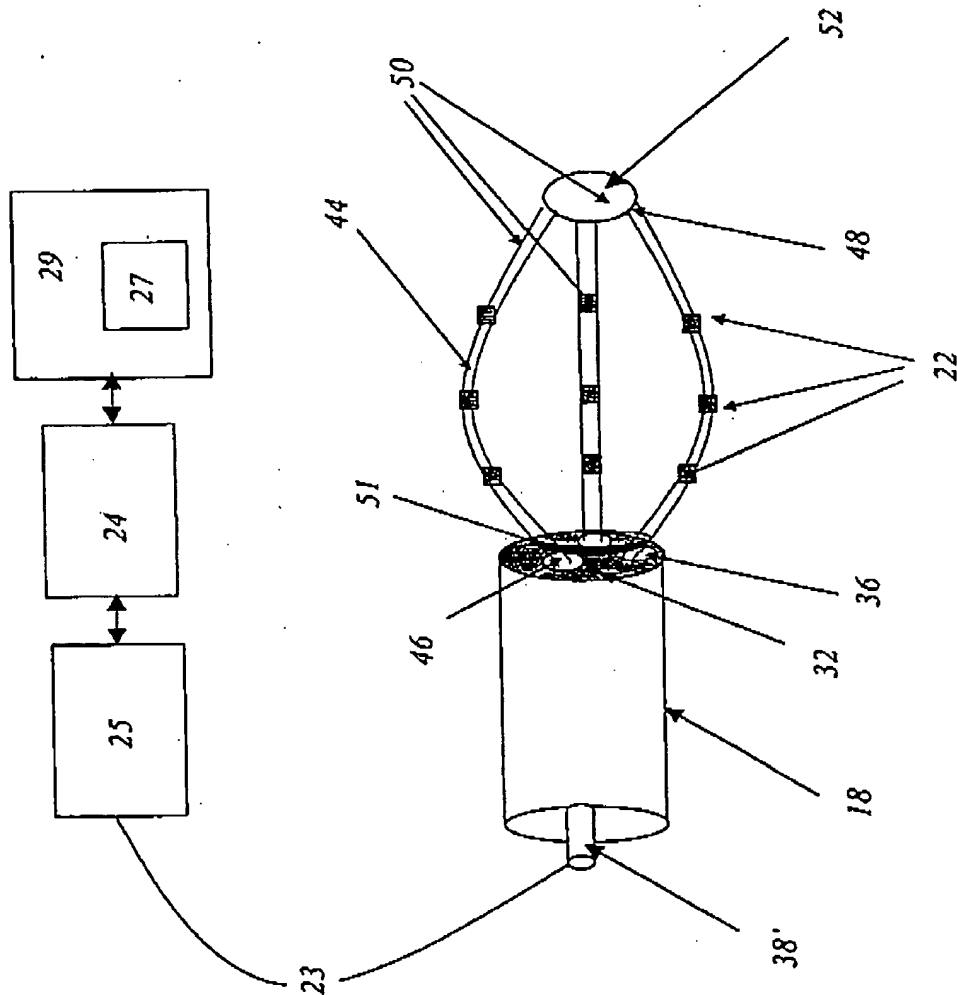

6/34

*FIG. 5A*



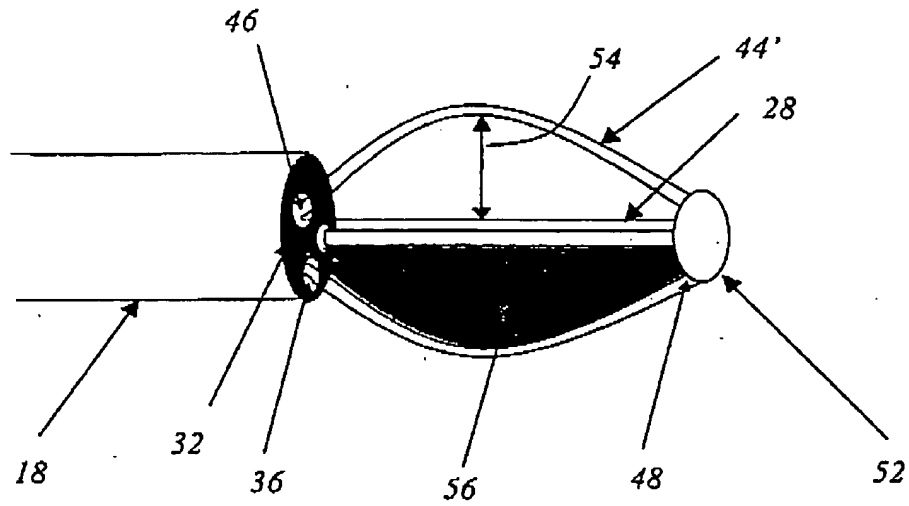

7/34

RYAN KROMHOLZ

FIG. 5B



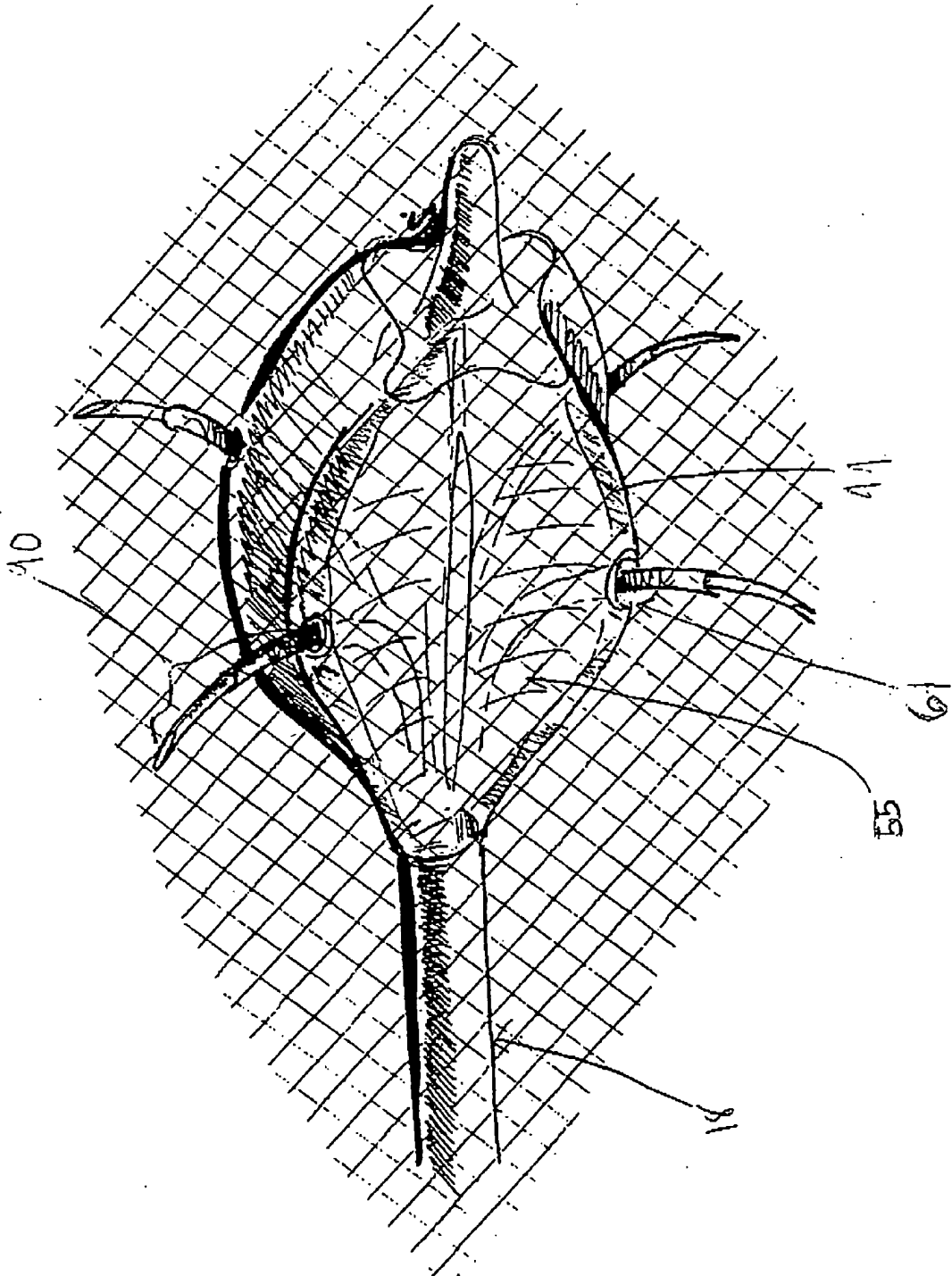

8/34

FIG. 6A

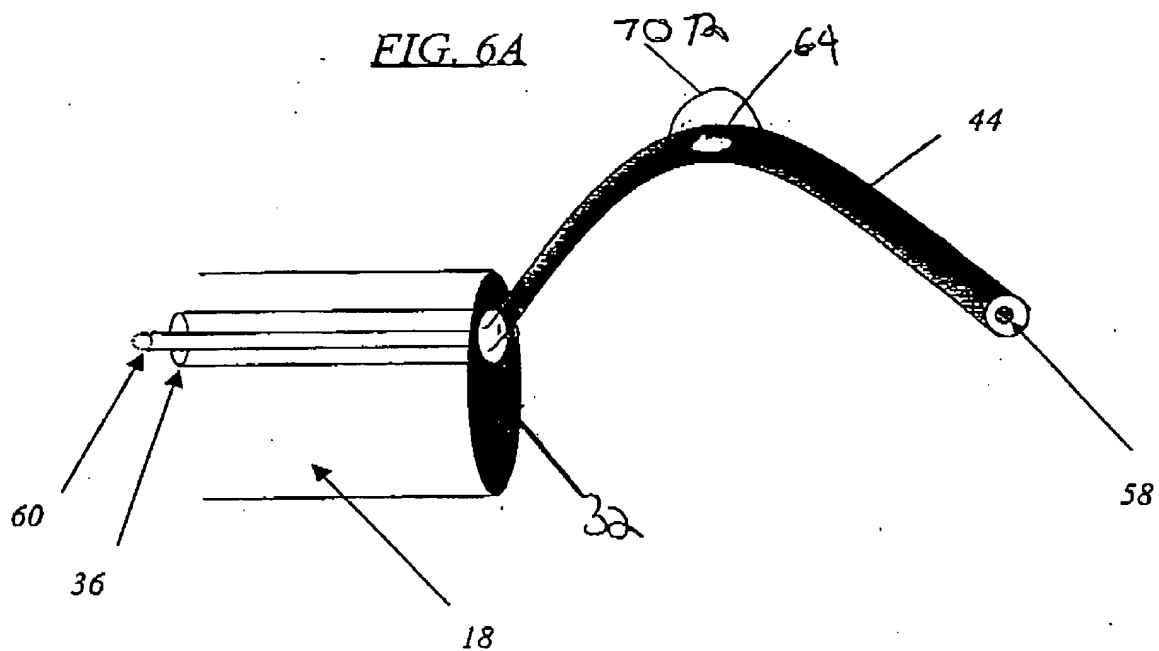

FIG. 6B



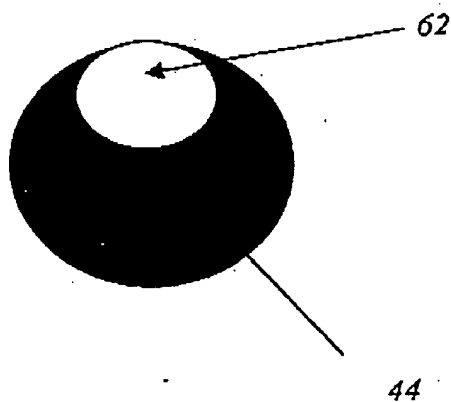

9/34



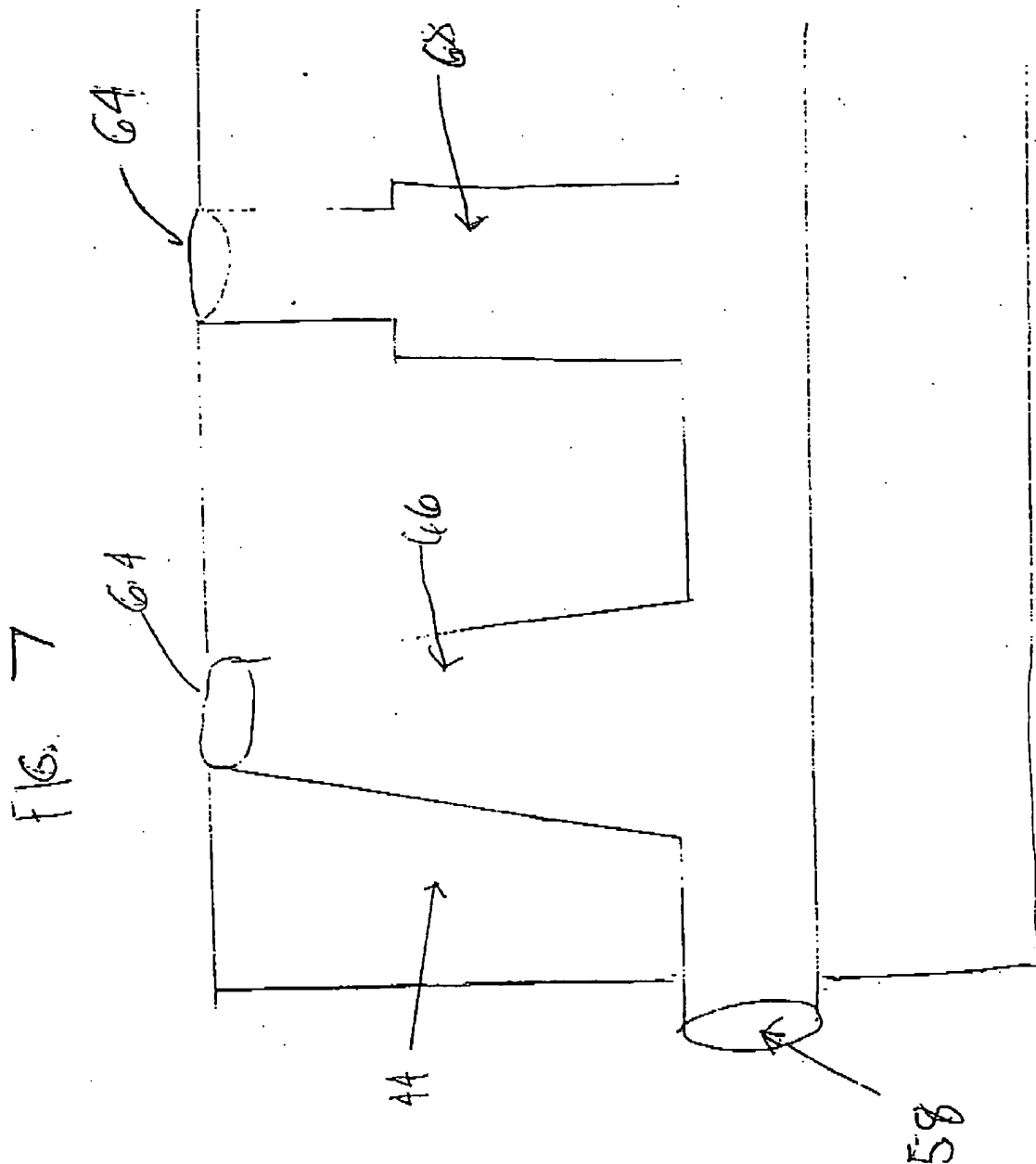

10/34

FIG. 8



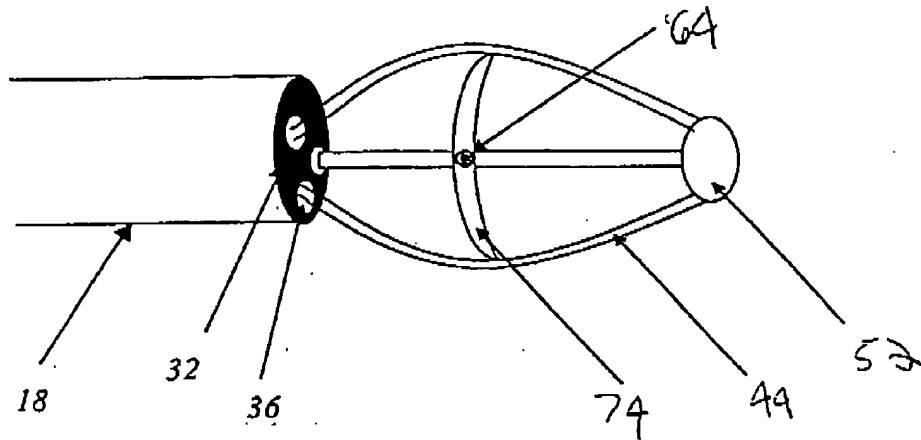

11/34

FIG. 9A

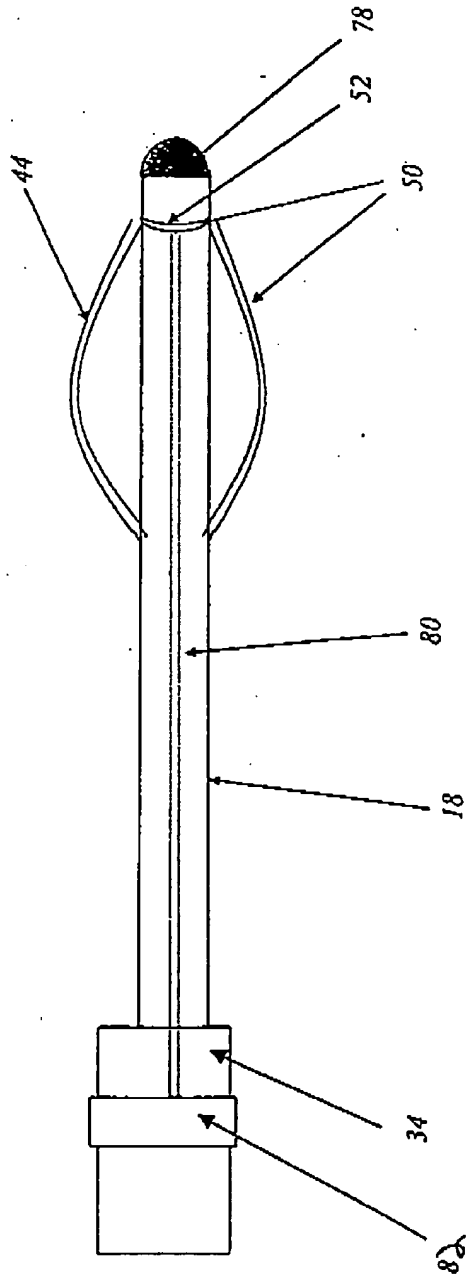

FIG. 9B



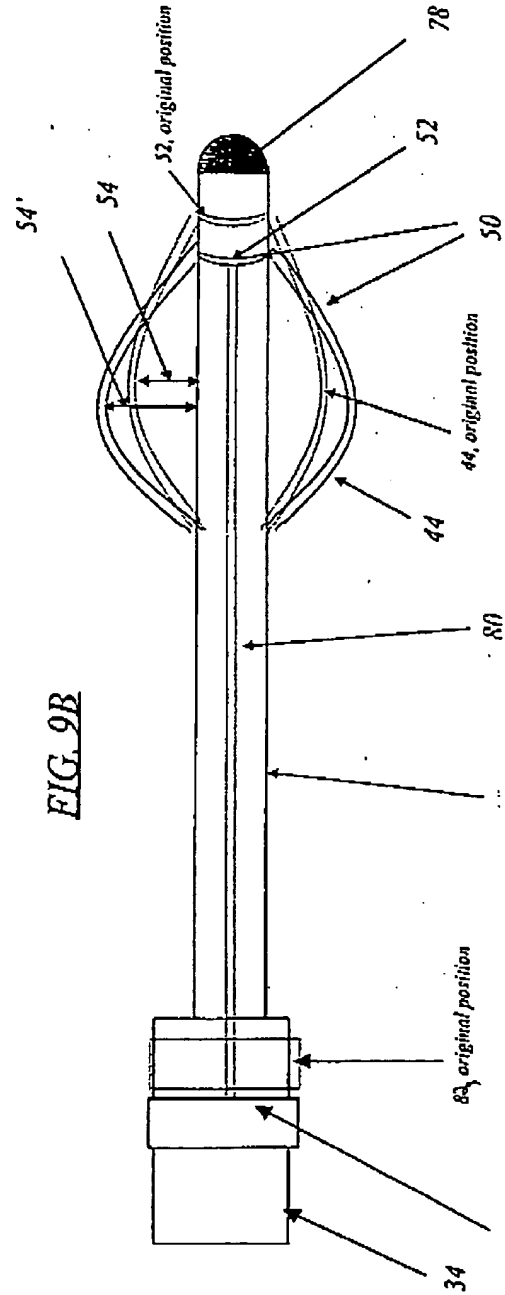

12/34

FIG. 10



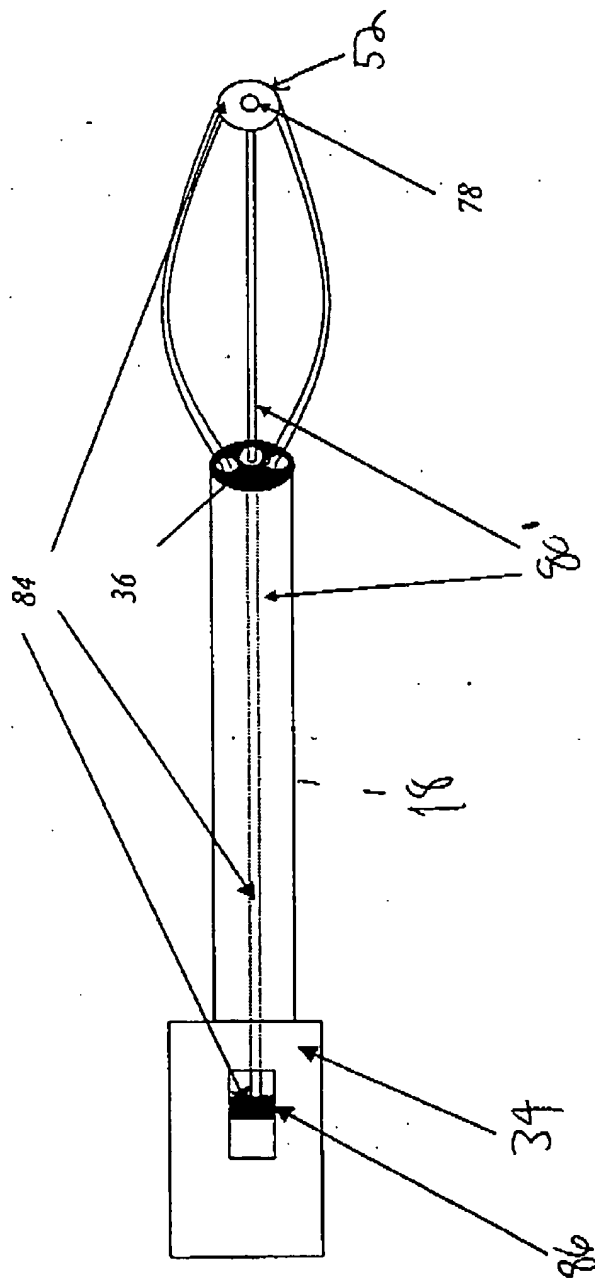

13/34

FIG. 11



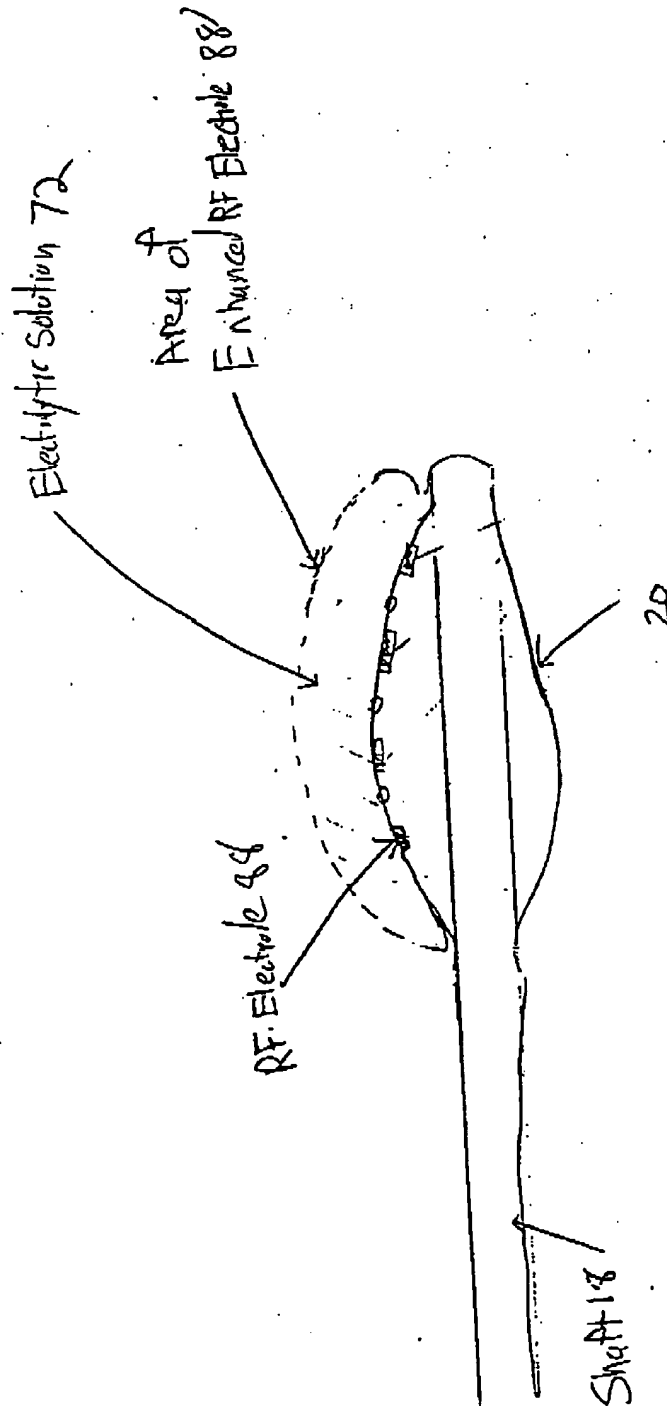

14/39

FIG 12



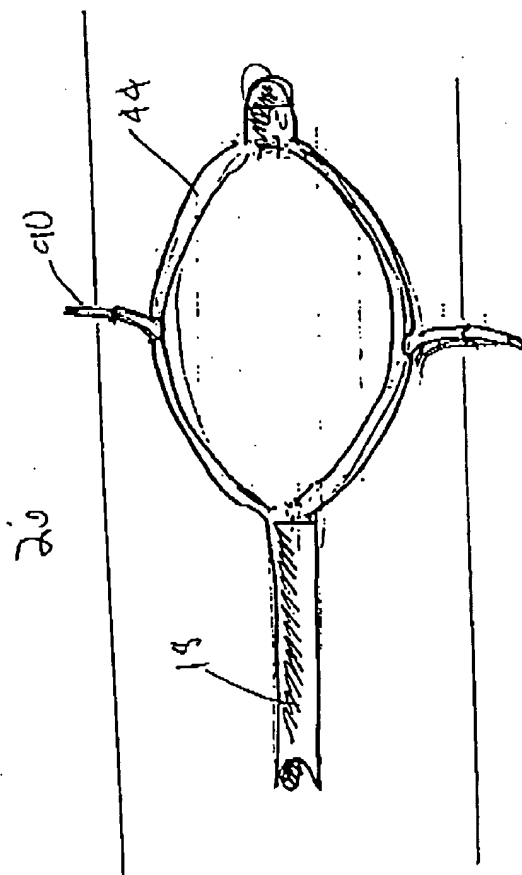

15/34

FIG. 13



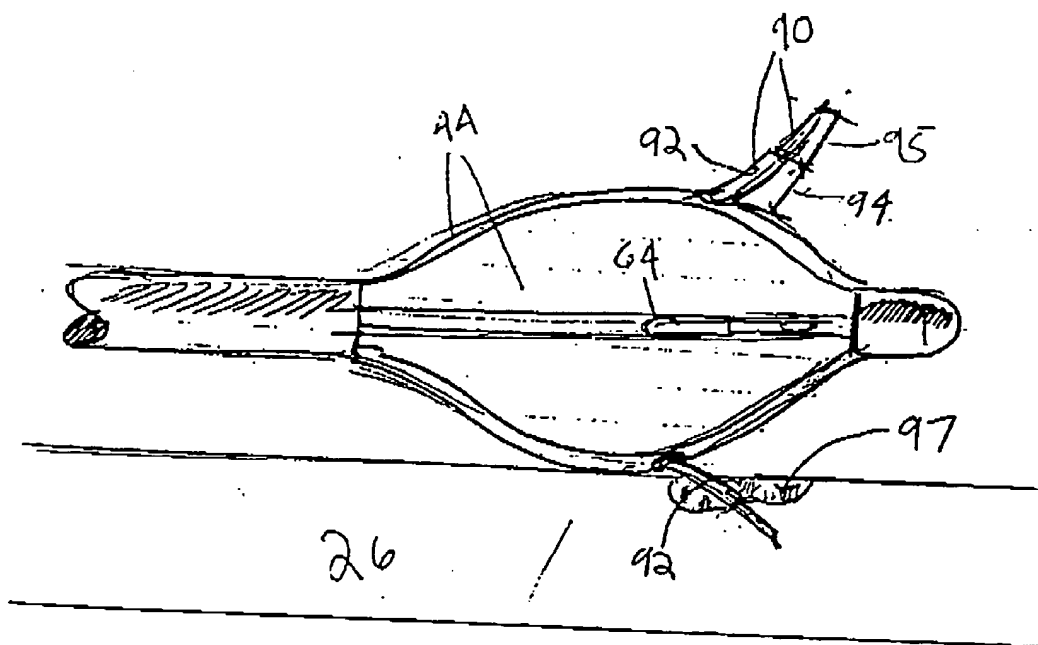

16/39

FIG. 14

26



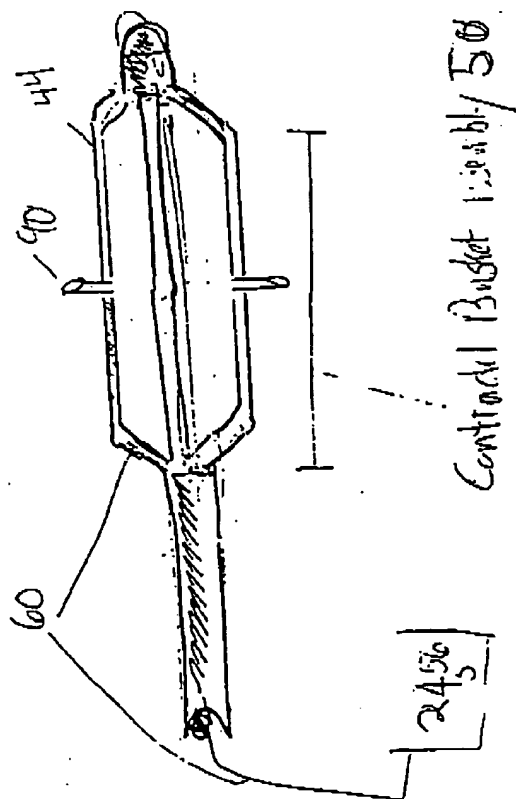

Contracted Bucket Assembly 50

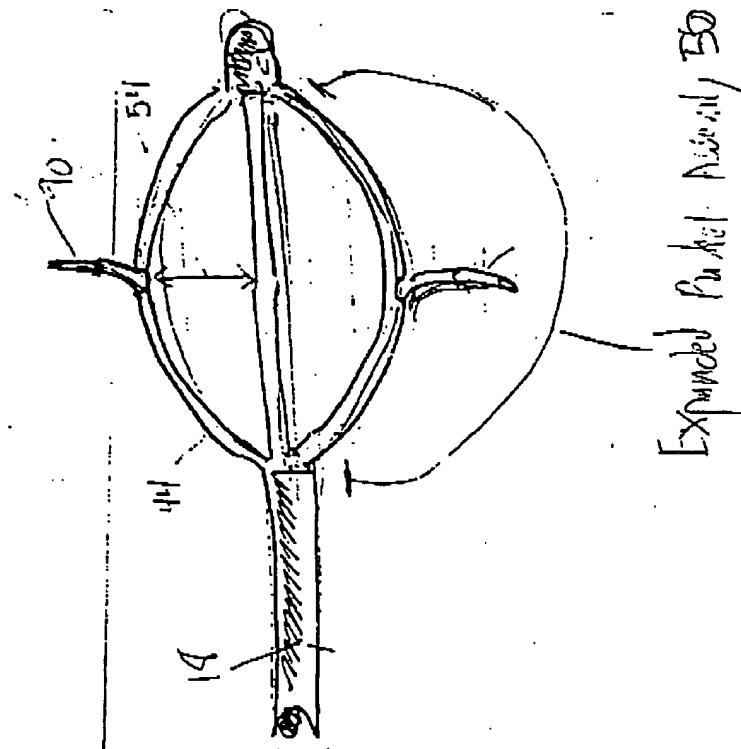

Expanded Bucket Assembly 50



17/34

FIG. 15



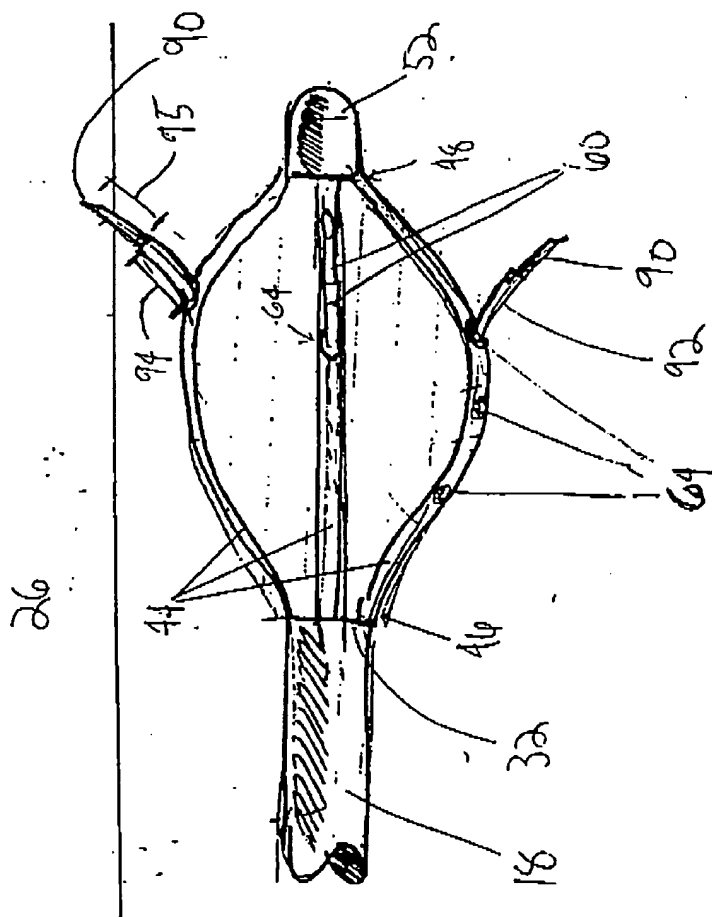

18/34

FLG 16

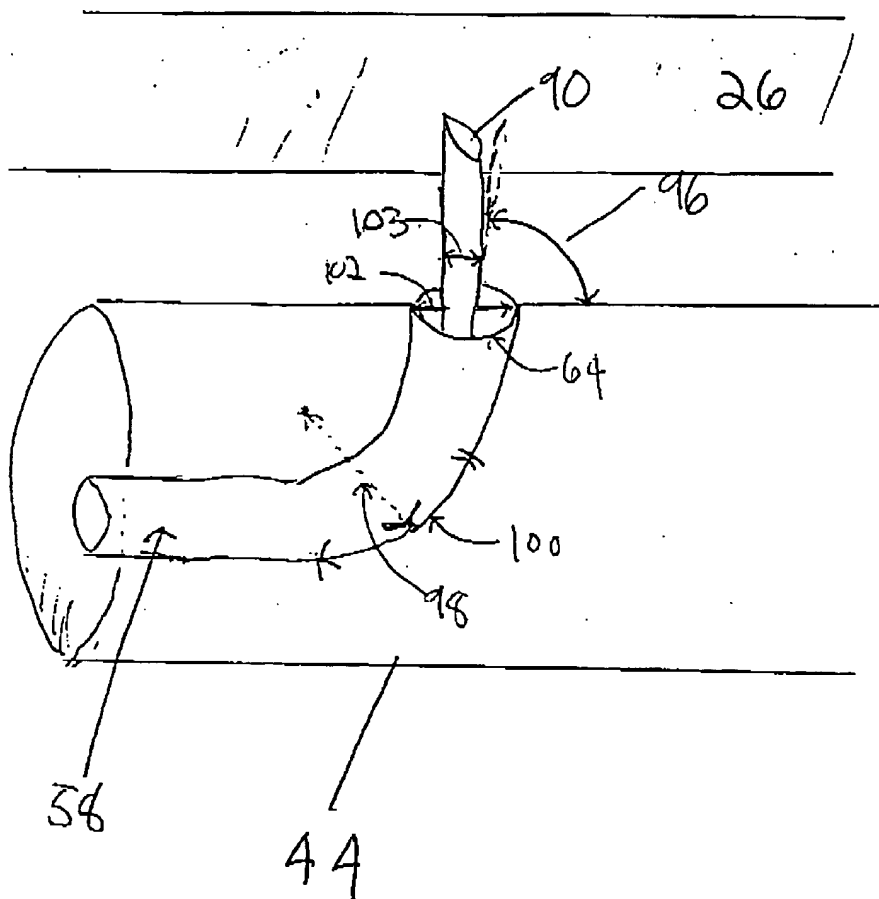

19/34

FIG. 17

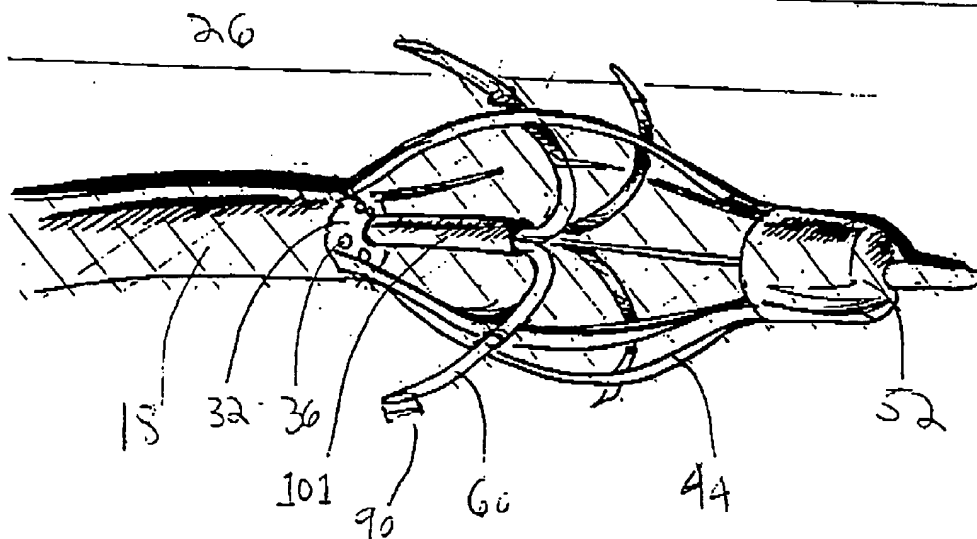

20/34

FIG. 18A Radial Electrode Pattern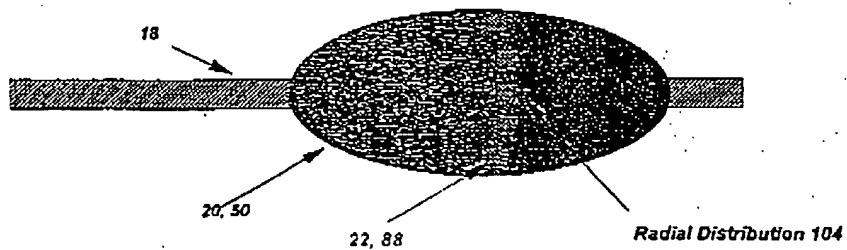 FIG. 18B Longitudinal Electrode Pattern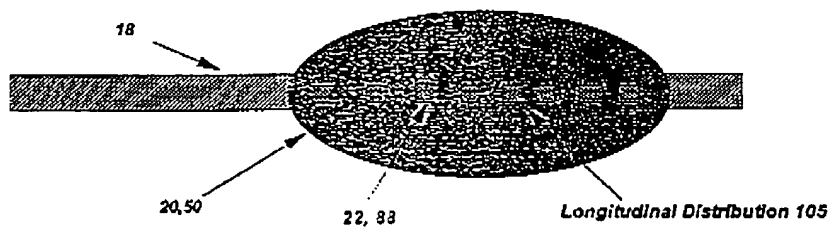 FIG. 18C Spiral Electrode Pattern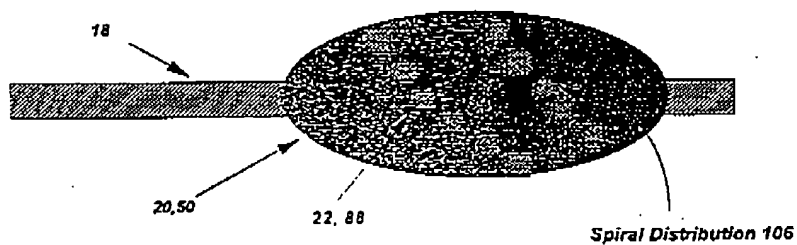 FIG. 18D Radial Electrode Pattern

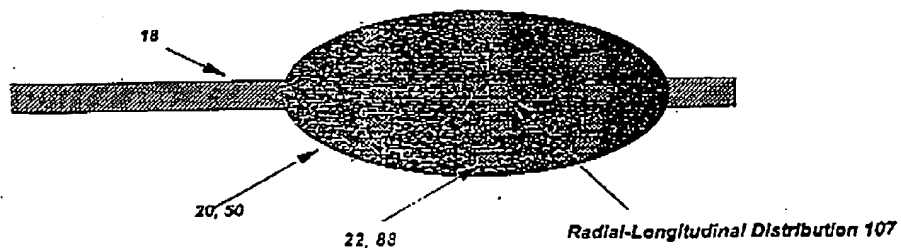

21/34

FIG. 19



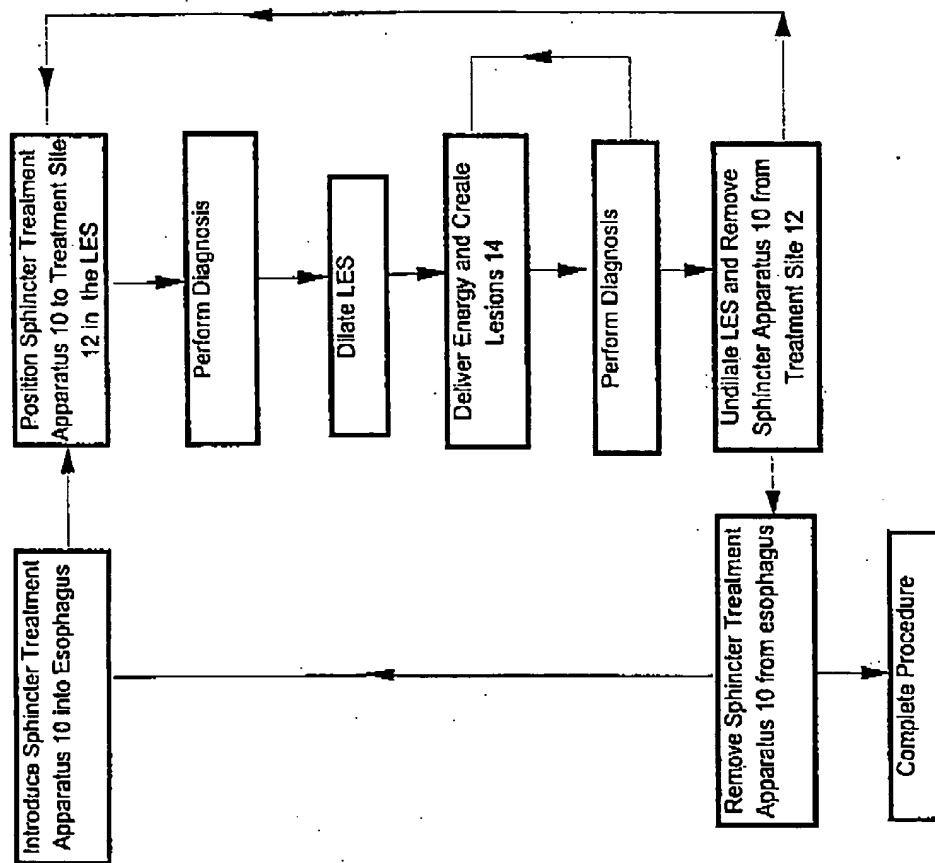

22/34

FIG. 20



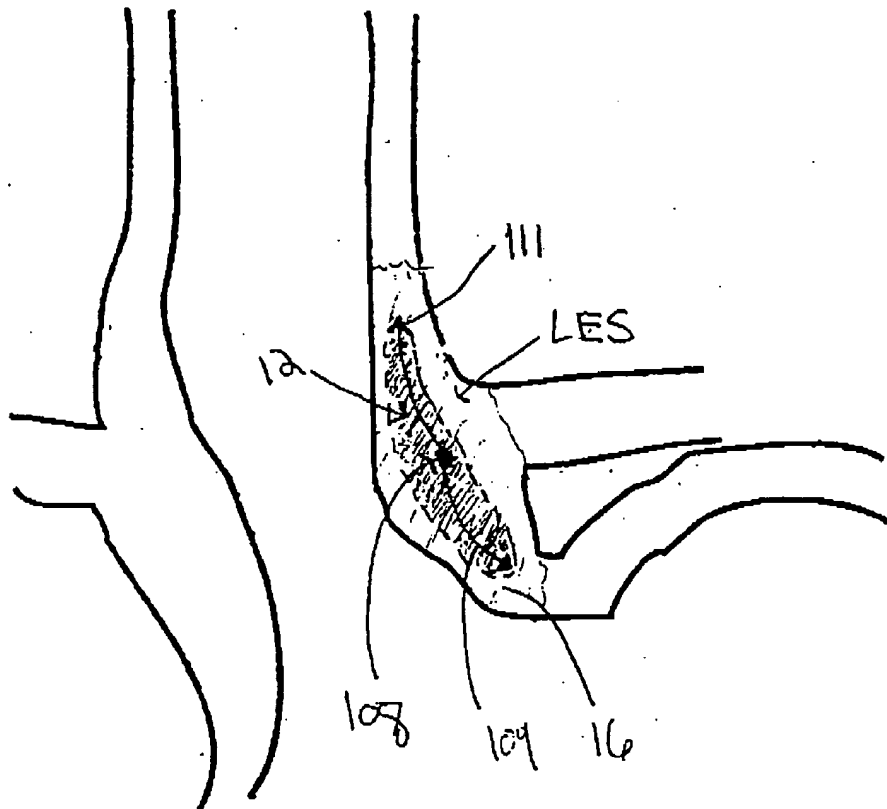

23/34

FIG 21

LC Smooth Muscle, 26



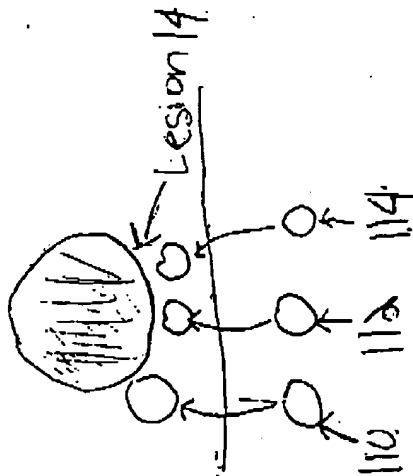

24/34

FIG. 22

Original Lesion 14

LES Smith Muscle, 26

Sheddy Lesion 14/



25/34

Fig. 23



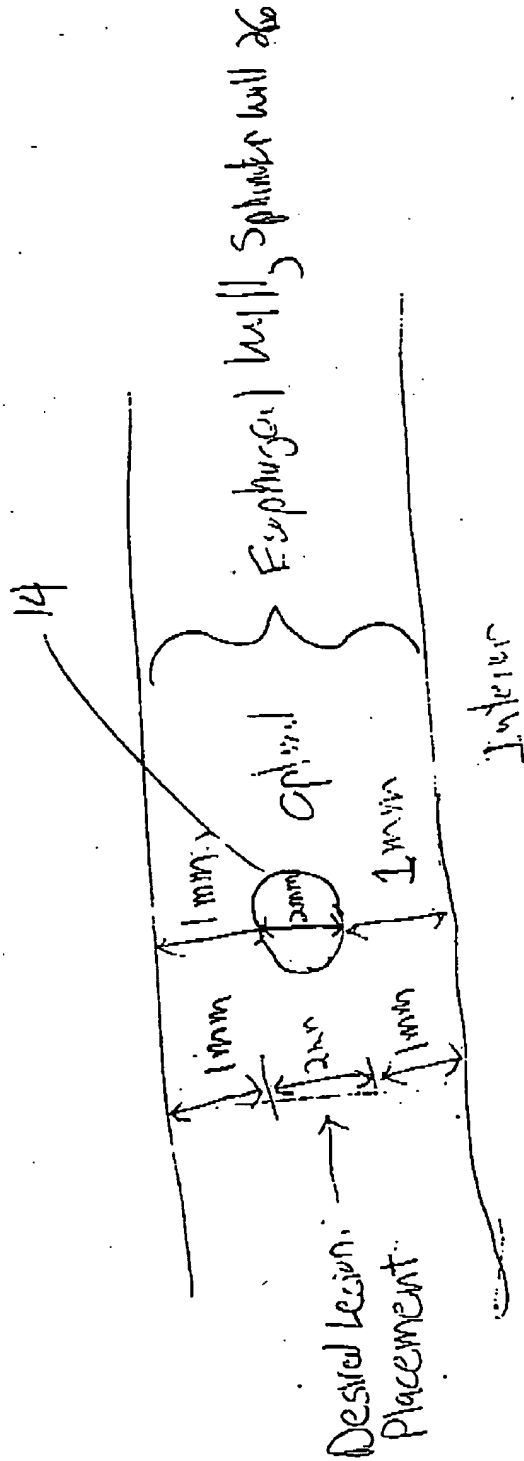

26/39



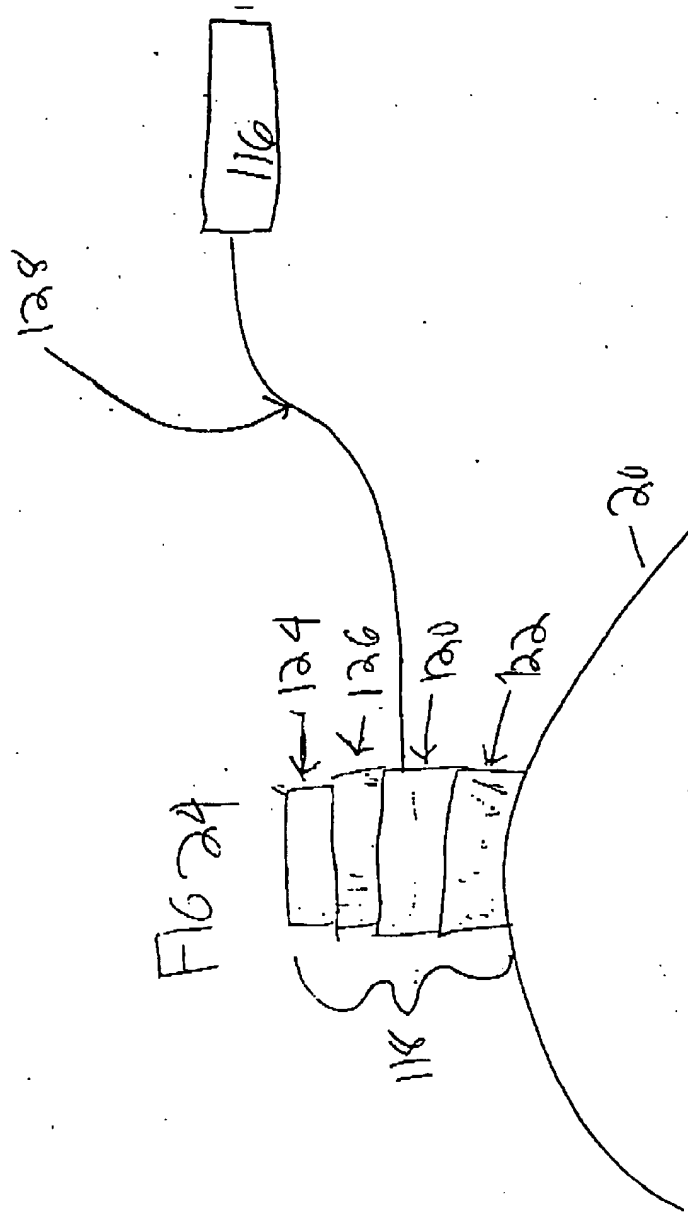

27/34

FIG 25B

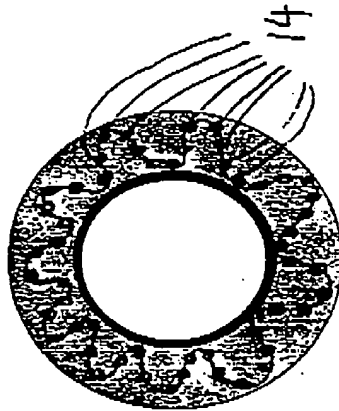

FIG 25D

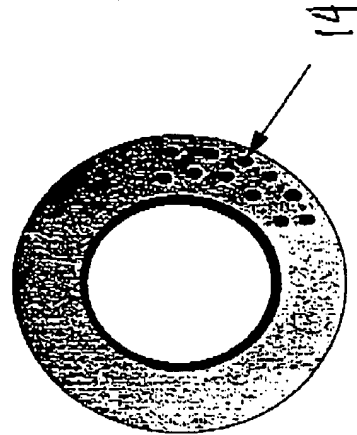

FIG 25A

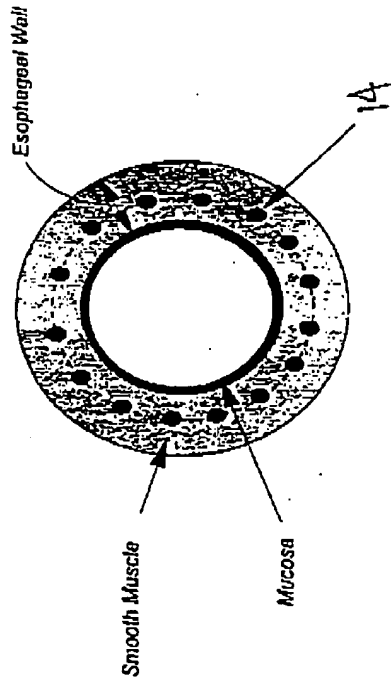

FIG 25C



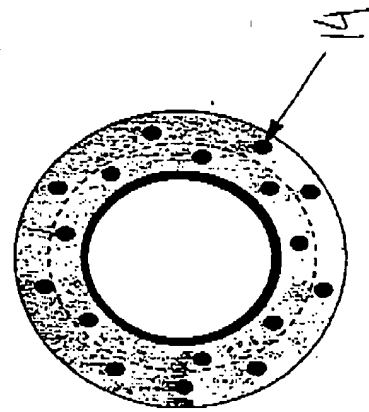

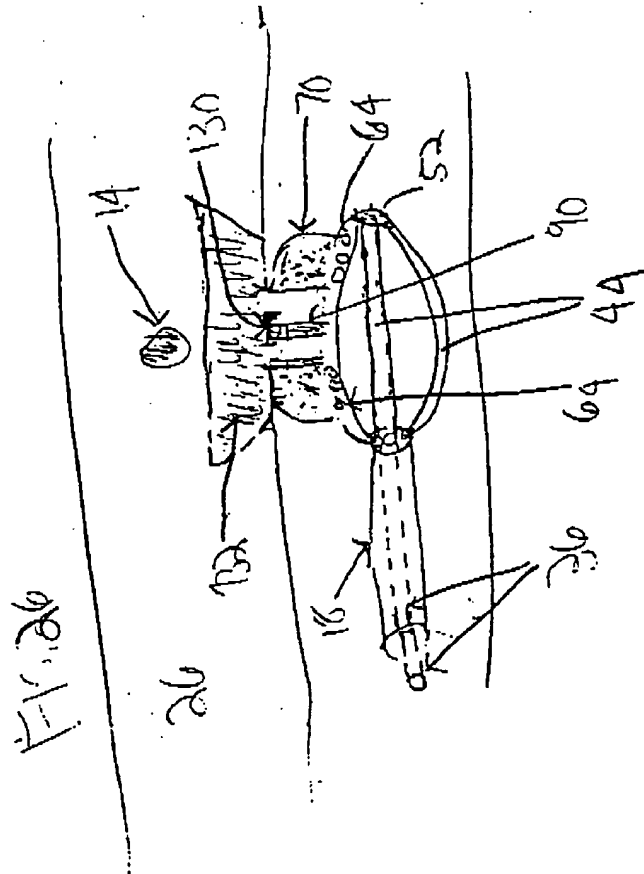

29/34

FIG 27



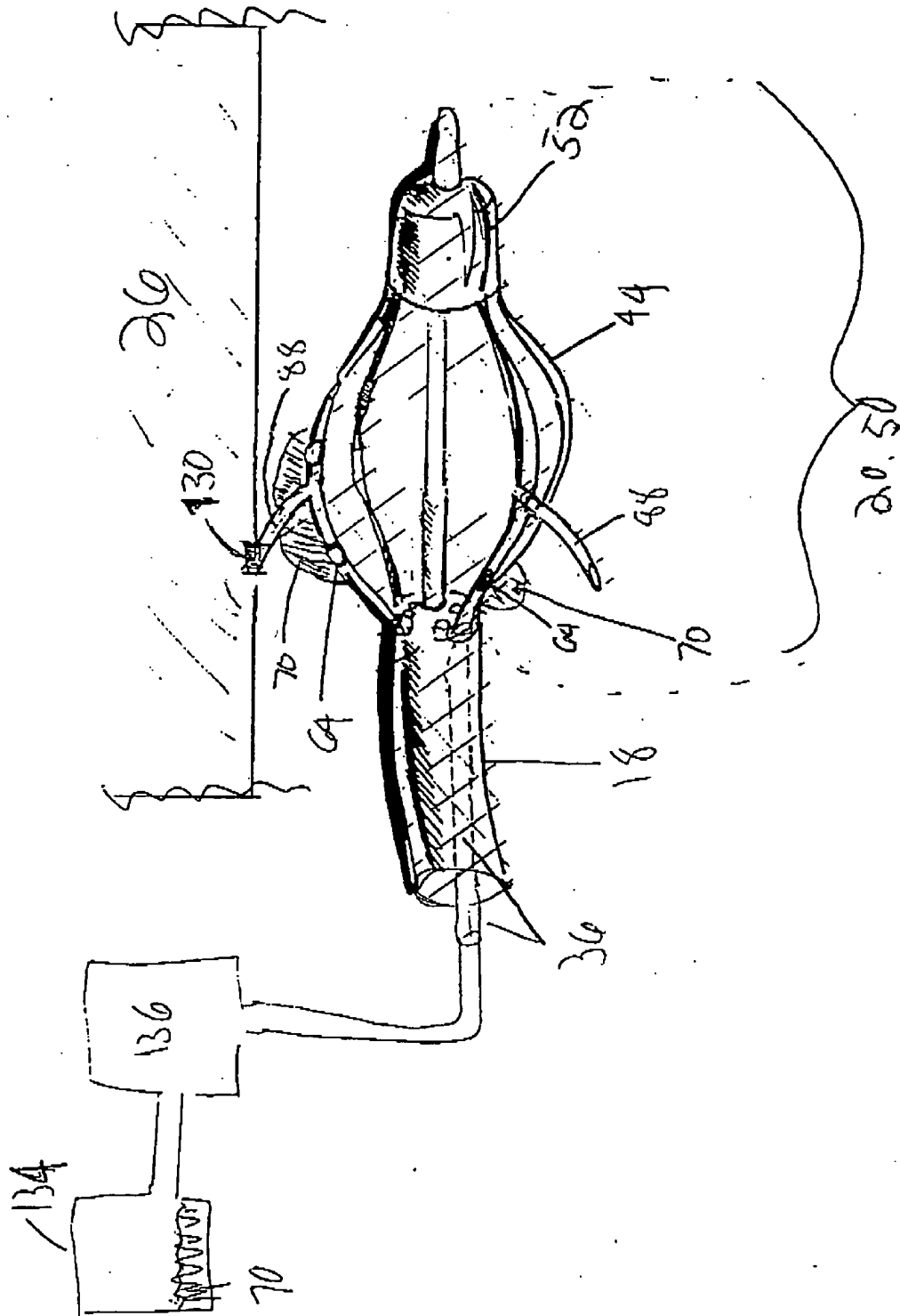

30/39



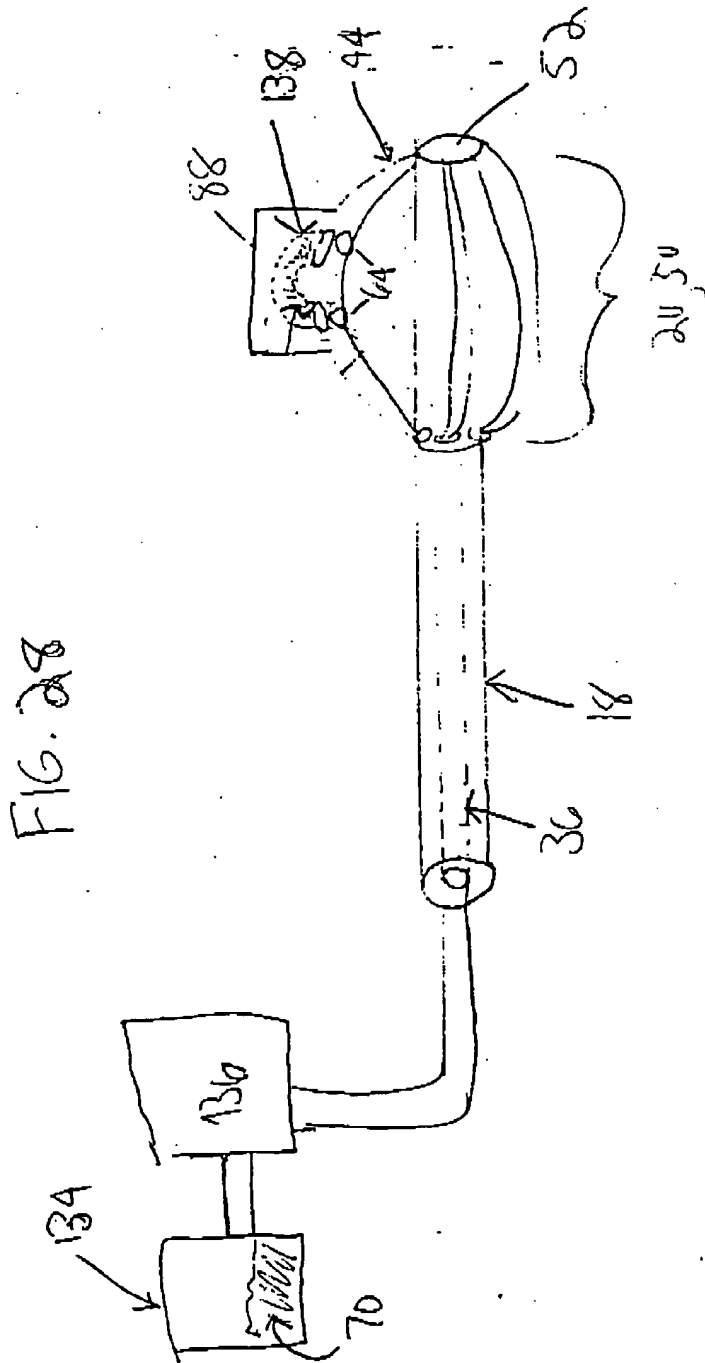

31/34



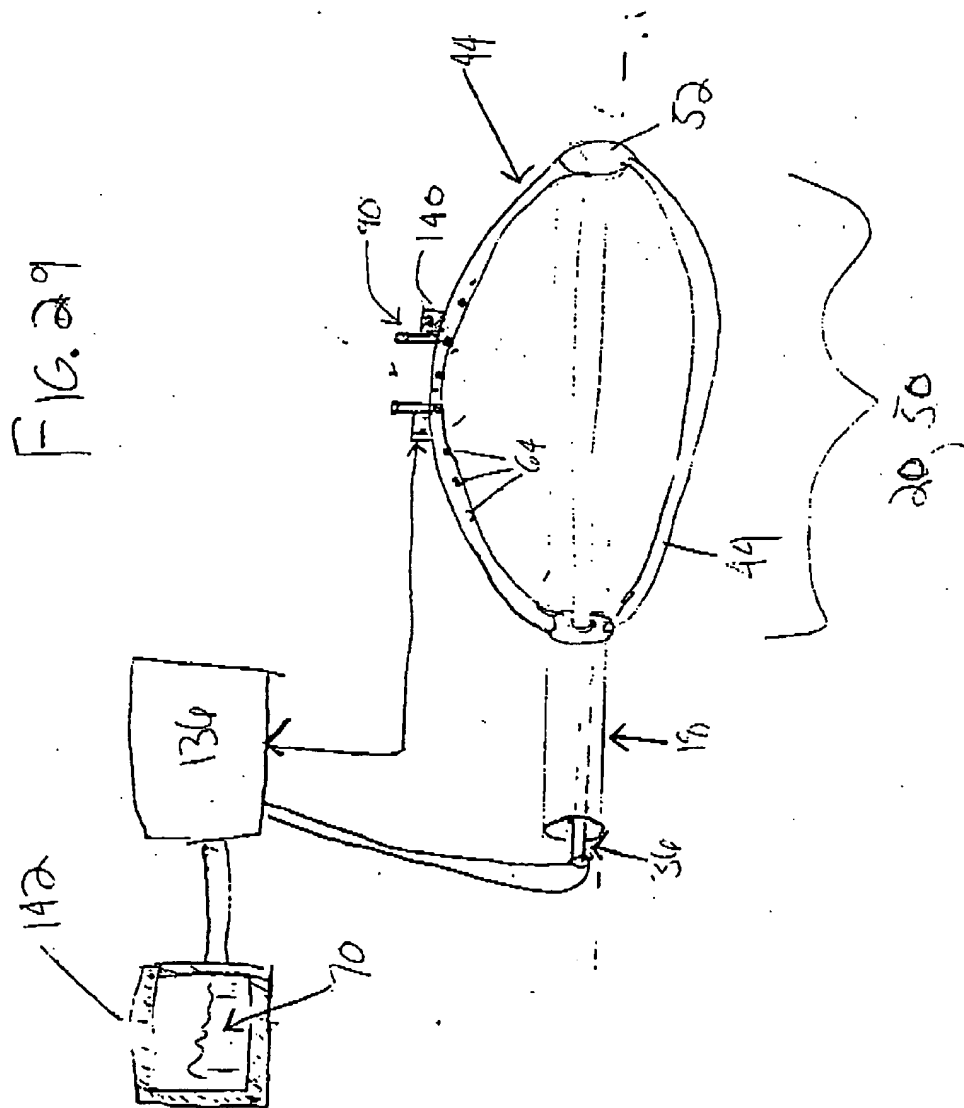

32/34

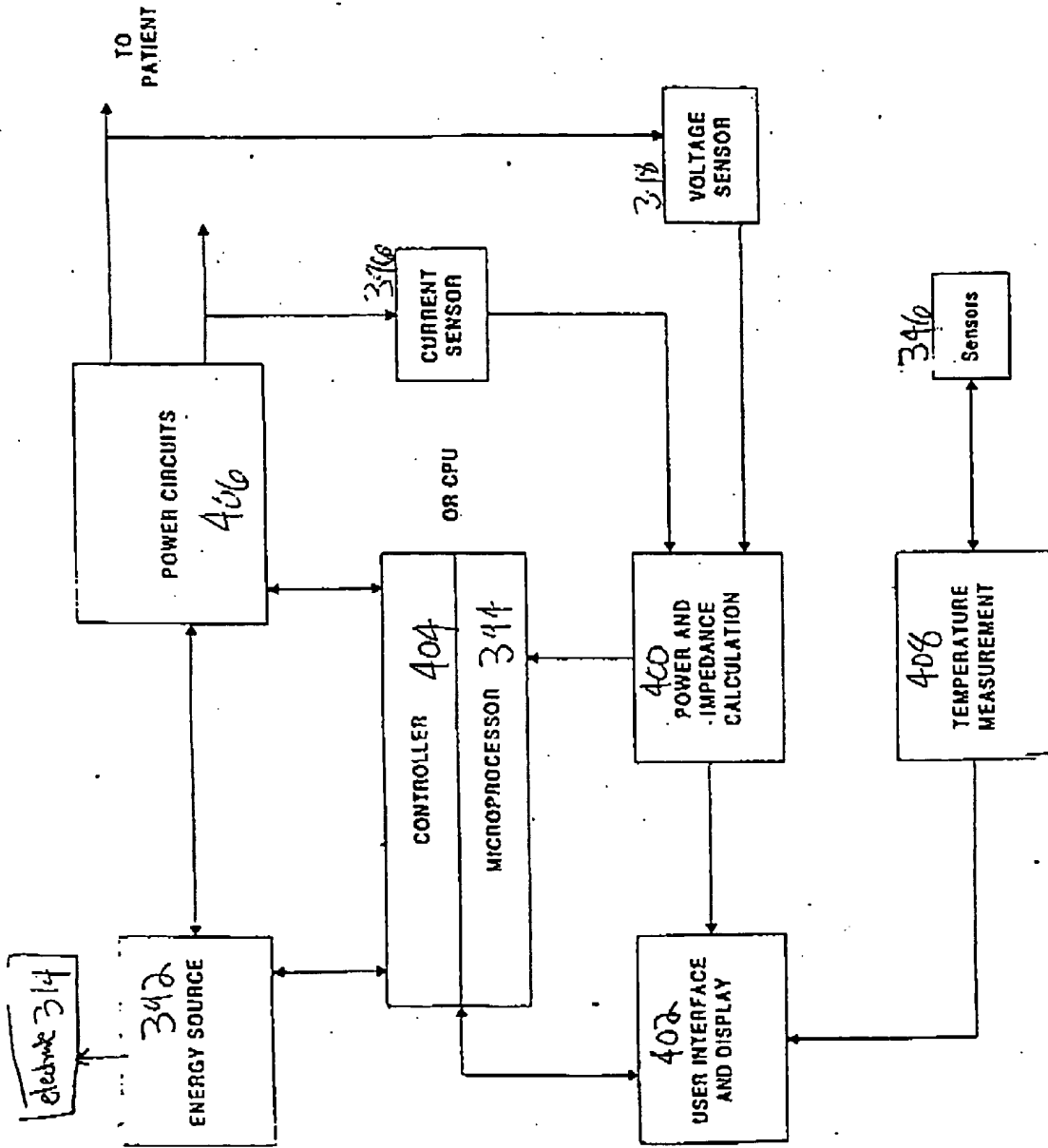

FIGURE 30



33/34

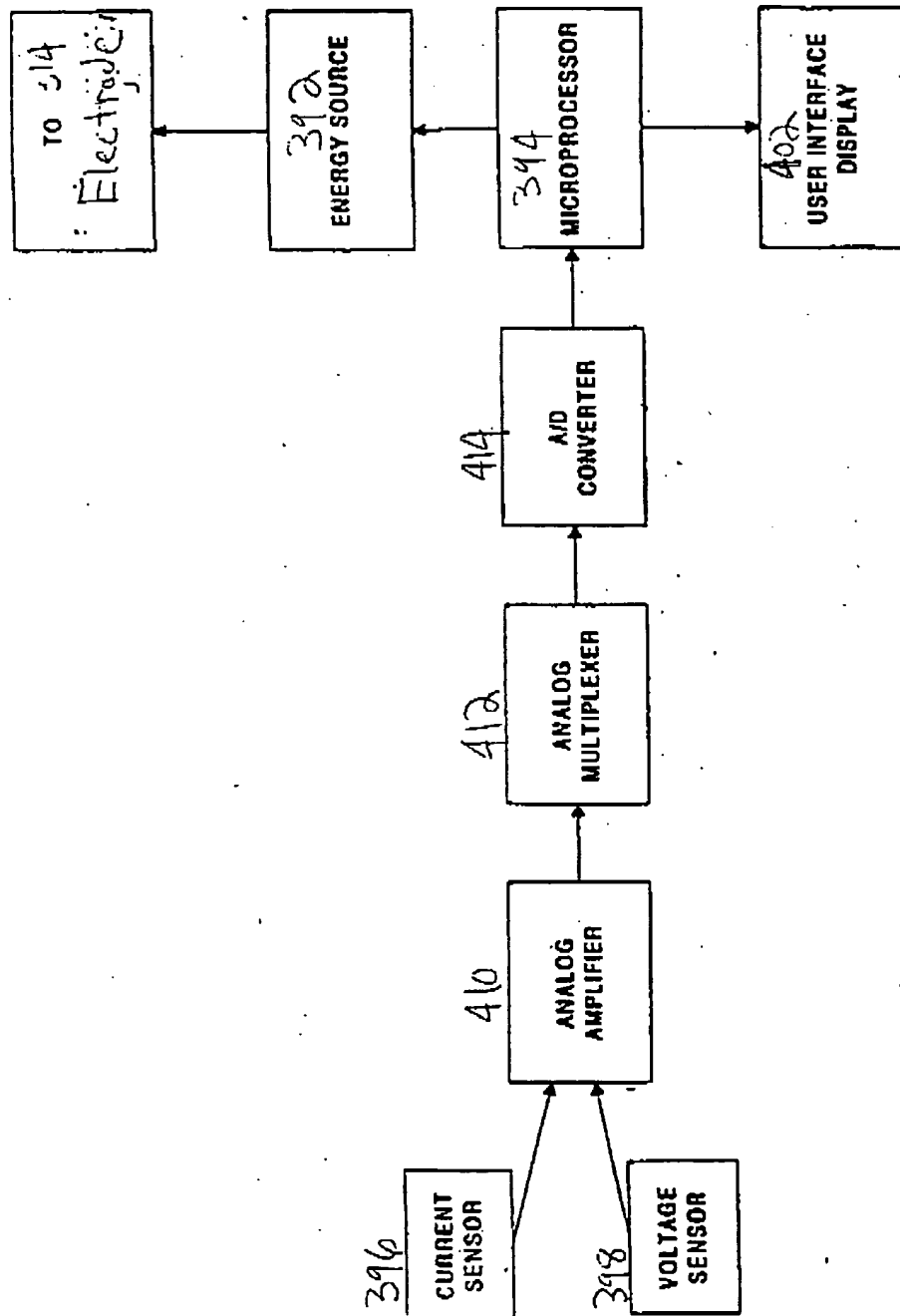

FIGURE 3

34/34

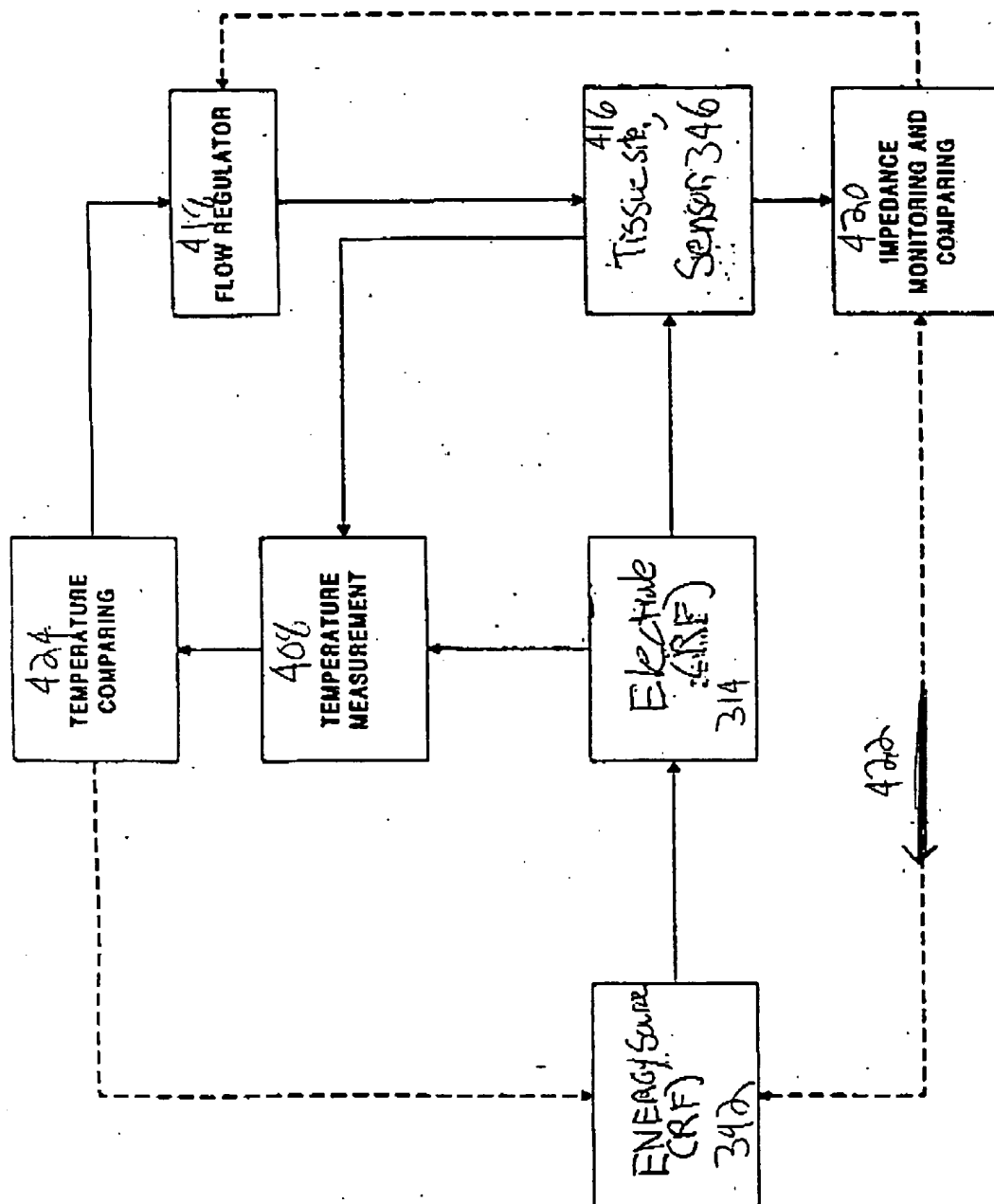

FIGURE 32